IRAP November 2015, Rush University Medical Center
Case #4

1) Dura H&E stain



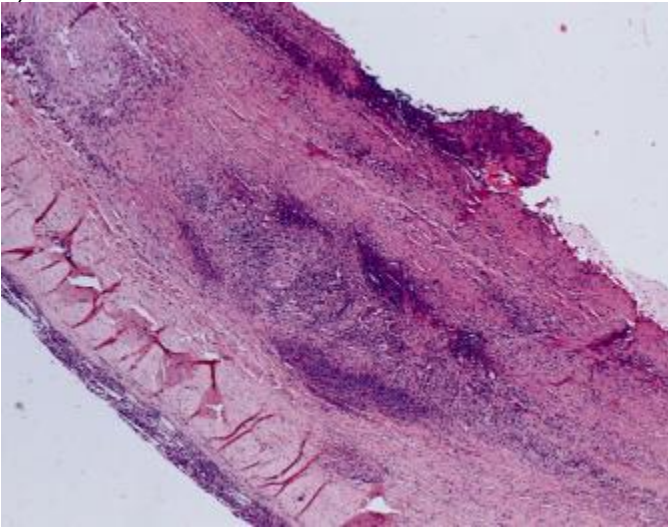

2) Dura H&E stain



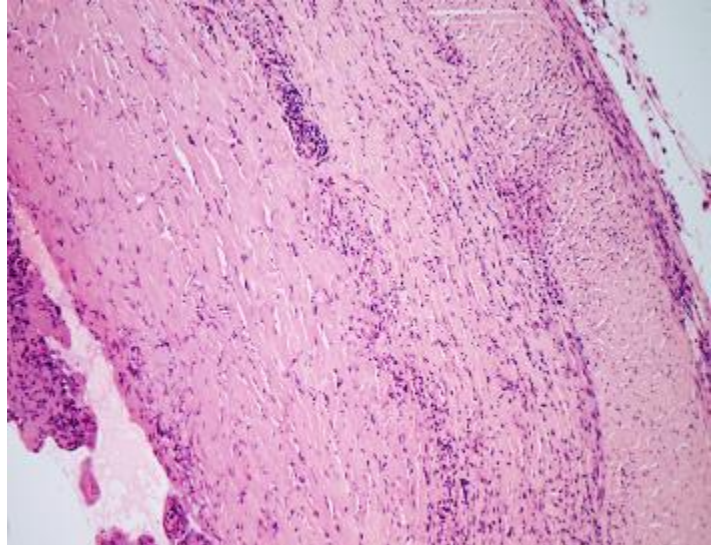

3) Dura H&E stain



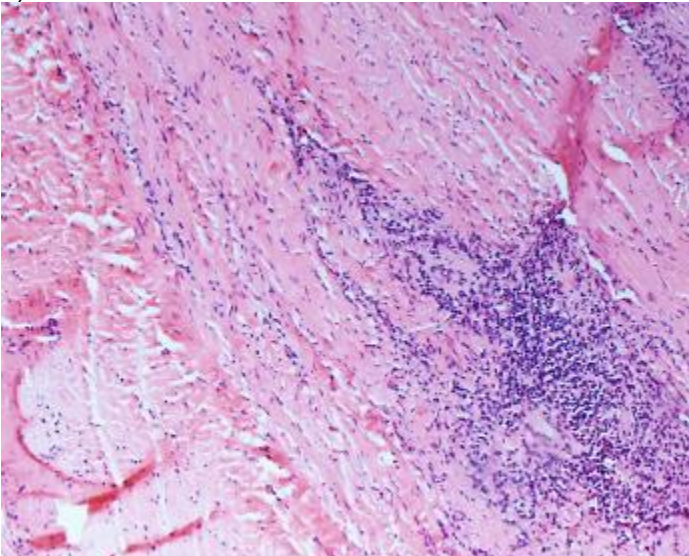

4) Brain H&E stain



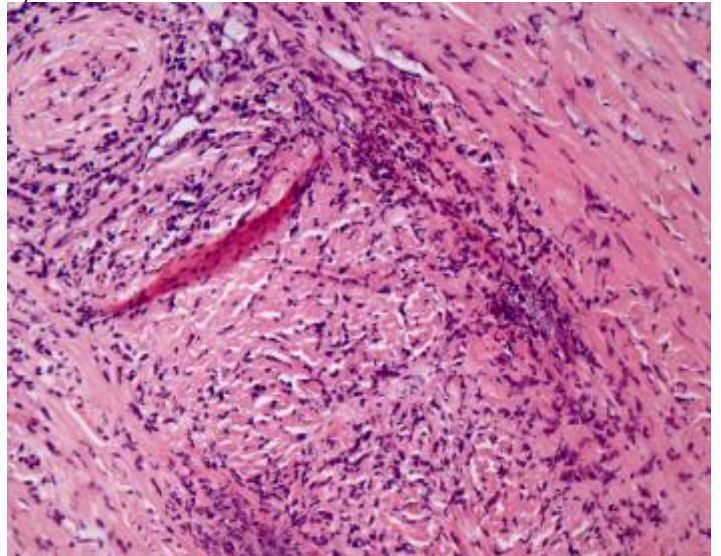

5) Dura H&E stain

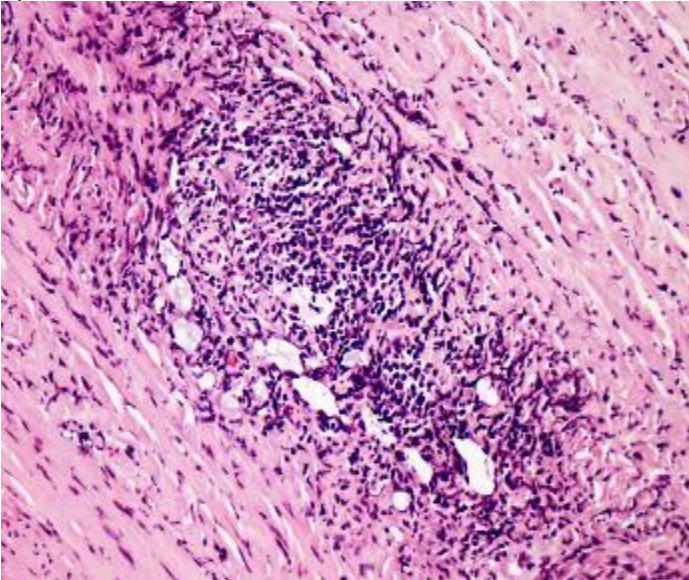

6) Dura H&E stain

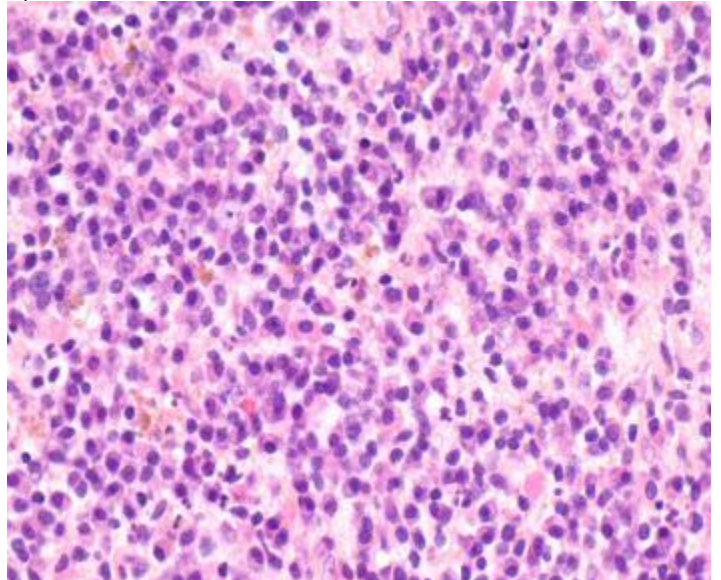

IRAP November 2015, Rush University Medical Center
Case # 4

1) Brain H&E stain



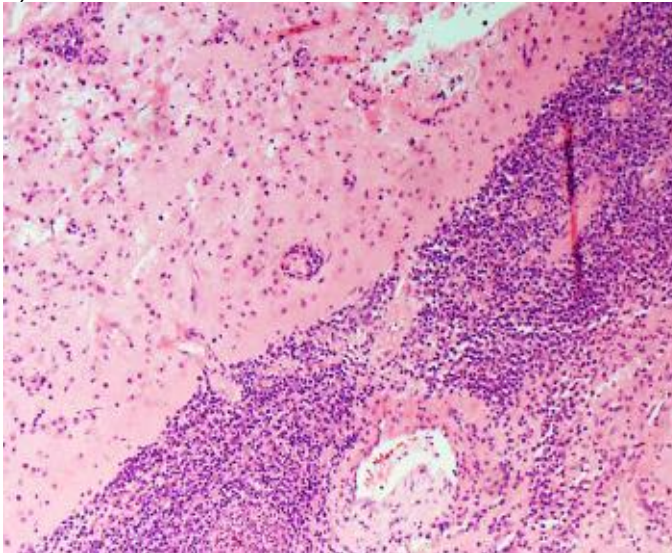

2) Brain H&E stain



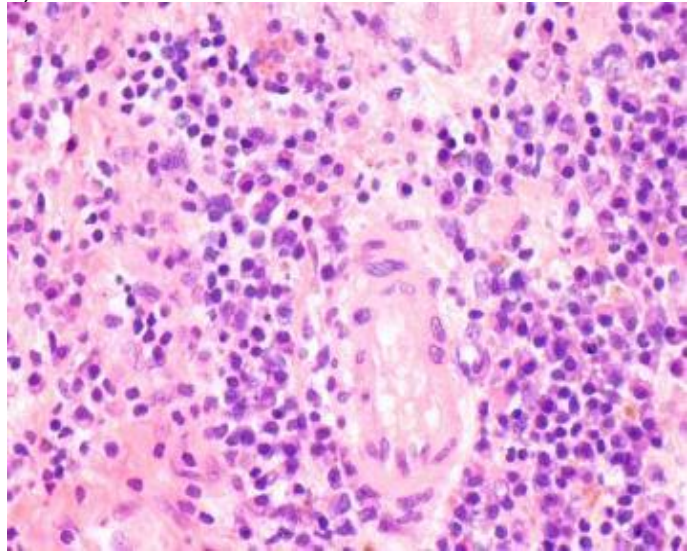

3) MRI T1 post-contrast, coronal view



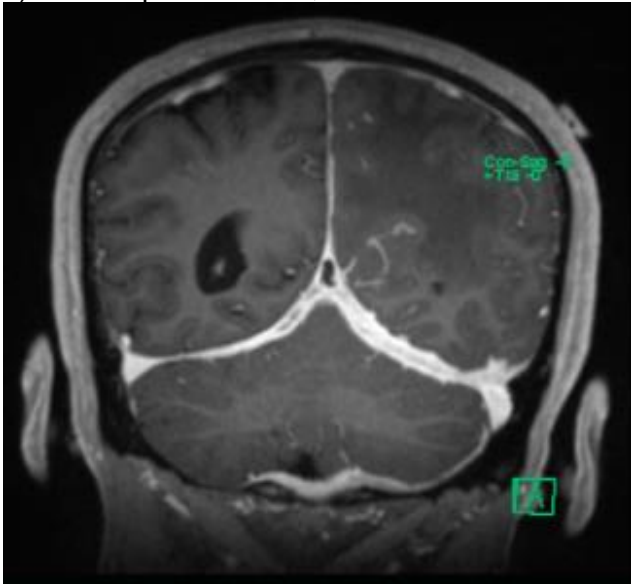

4) MRI T1 post-contrast, sagittal view



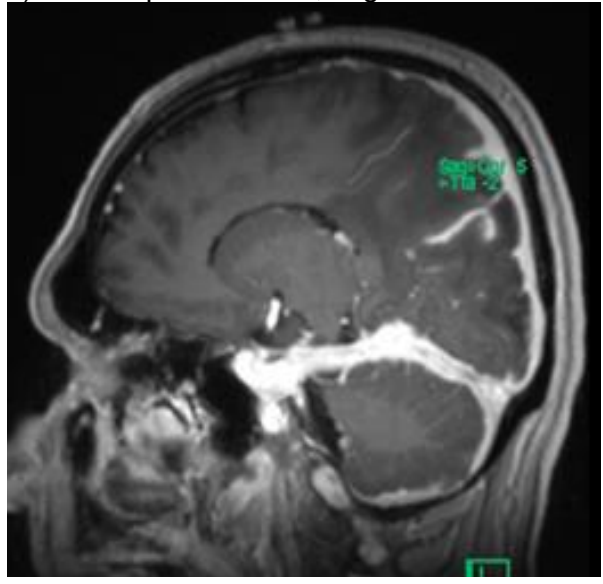

5) MRI T1 post-contrast, axial view



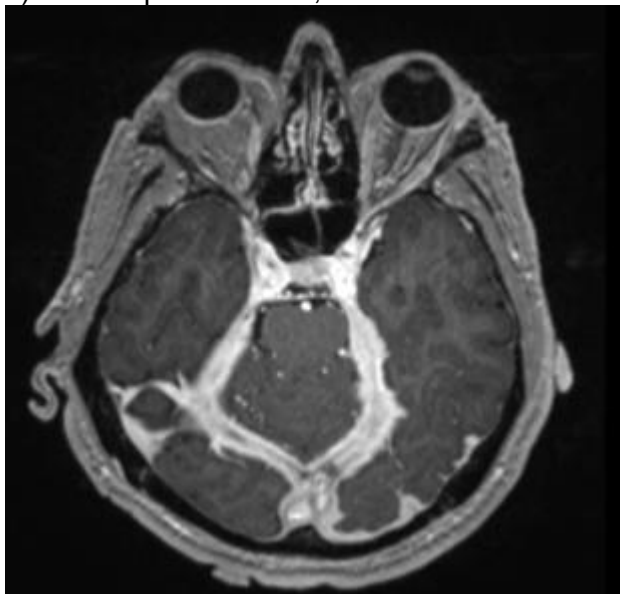

6) MRI FLAIR, axial view

